

Hartini MISLI, Farah HISAMONIE KOH, Vui Heng CHONG



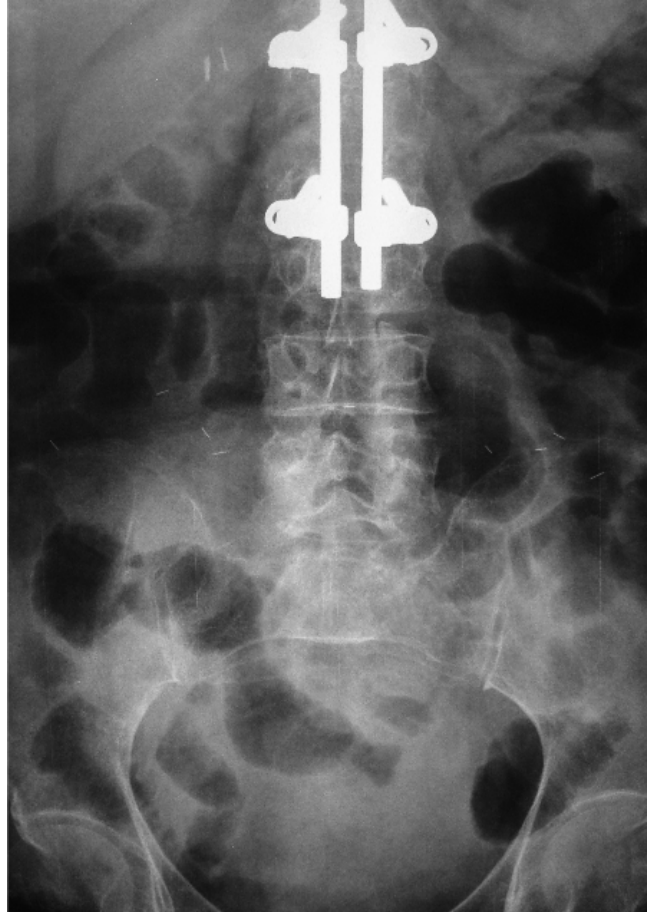

A 62-year-old Malay lady presented with lower abdominal pain and constipation. An abdominal radiograph was ordered and the film is shown above.

What are the foreign bodies seen?

Answer: refer to page 154

Correspondence author: Hartini MISLI
Department of Medicine, RIPAS Hospital,
Bandar Seri Begawan BA 1710,
Brunei Darussalam.
Tel: +673 2242424 Ext 6565
E mail: hartini131@gmail.com