



OFFICIAL PUBLICATION OF
THE MINISTRY OF HEALTH,
BRUNEI DARUSSALAM

Brunei International Medical Journal

Volume 14

14 May 2018 (28 Syaaban 1439H)

UNILATERAL VOCAL CORD PARALYSIS SECONDARY TO RECURRENT LARYNGEAL NERVE STRETCHING FROM MEDIASTINAL SHIFT AFTER PNEUMONECTOMY.

Ameen SAIFUL AZHAR¹, Marina MAT BAKI¹, Thean Yean KEW².

¹Department of Otorhinolaryngology and Department of Radiology², University Kebangsaan Malaysia Medical Centre, Kuala Lumpur, Malaysia.

ABSTRACT

Unilateral vocal cord paralysis (UVCP) is not uncommon and can be due to various causes such as iatrogenic injuries, neoplasm or idiopathic. Damage to vagus nerve and its recurrent laryngeal nerve branch may paralyse the laryngeal muscles causing dysphonia, breathiness, vocal fatigue and aspiration. We reported a rare case of left UVCP where the paralysis was caused by the stretching of left recurrent laryngeal nerve after the patient had undergone right pneumonectomy several years earlier due to lung fungal infection. Patient underwent injection laryngoplasty at our centre and her dysphonia improved temporarily.

Keywords: Laryngoplasty, Medialisation, Pneumonectomy, Recurrent laryngeal nerve injuries, Vocal cord paralysis, unilateral.

Brunei International Medical Journal (BIMJ)

Official Publication of the Ministry of Health, Brunei Darussalam

EDITORIAL BOARD

Editor-in-Chief	William Chee Fui CHONG
Sub-Editors	Vui Heng CHONG Ketan PANDE
Editorial Board Members	Nazar LUQMAN Muhd Syafiq ABDULLAH Alice Moi Ling YONG Ahmad Yazid ABDUL WAHAB Jackson Chee Seng TAN Dipo OLABUMUYI Pemasiri Upali TELISINGHE Roselina YAAKUB Pengiran Khairol Asmee PENGIRAN SABTU Dayangku Siti Nur Ashikin PENGIRAN TENGAH

INTERNATIONAL EDITORIAL BOARD MEMBERS

Lawrence HO Khok Yu (Singapore)	Surinderpal S BIRRING (United Kingdom)
Emily Felicia Jan Ee SHEN (Singapore)	Leslie GOH (United Kingdom)
John YAP (United Kingdom)	Chuen Neng LEE (Singapore)
Christopher HAYWARD (Australia)	Jimmy SO (Singapore)
Jose F LAPENA (Philippines)	Simon Peter FROSTICK (United Kingdom)

Advisor

Wilfred PEH (Singapore)

Past Editors

Nagamuttu RAVINDRANATHAN
Kenneth Yuh Yen KOK

Proof reader

John WOLSTENHOLME (CfBT Brunei Darussalam)

Aim and Scope of Brunei International Medical Journal

The Brunei International Medical Journal (BIMJ) is a six monthly peer reviewed official publication of the Ministry of Health under the auspices of the Clinical Research Unit, Ministry of Health, Brunei Darussalam.

The BIMJ publishes articles ranging from original research papers, review articles, medical practice papers, special reports, audits, case reports, images of interest, education and technical/innovation papers, editorials, commentaries and letters to the Editor. Topics of interest include all subjects that relate to clinical practice and research in all branches of medicine, basic and clinical including topics related to allied health care fields. The BIMJ welcomes manuscripts from contributors, but usually solicits reviews articles and special reports. Proposals for review papers can be sent to the Managing Editor directly. Please refer to the contact information of the Editorial Office.

Instruction to authors

Manuscript submissions

All manuscripts should be sent to the Managing Editor, BIMJ, Ministry of Health, Brunei Darussalam; e-mail: editor-in-chief@bimjonline.com. Subsequent correspondence between the BIMJ and authors will, as far as possible via should be conducted via email quoting the reference number.

Conditions

Submission of an article for consideration for publication implies the transfer of the copyright from the authors to the BIMJ upon acceptance. The final decision of acceptance rests with the Editor-in-Chief. All accepted papers become the permanent property of the BIMJ and may not be published elsewhere without written permission from the BIMJ.

Ethics

Ethical considerations will be taken into account in the assessment of papers that have experimental investigations of human or animal subjects. Authors should state clearly in the Materials and Methods section of the manuscript that institutional review board has approved the project. Those investigators without such review boards should ensure that the principles outlined in the Declaration of Helsinki have been followed.

Manuscript categories

Original articles

These include controlled trials, interventional studies, studies of screening and diagnostic tests, outcome studies, cost-effectiveness analyses, and large-scale epidemiological studies. Manuscript should include the following; introduction, materials and methods, results and conclusion. The objective should be stated clearly in the introduction. The text should not exceed 2500 words and references not more than 30.

Review articles

These are, in general, invited papers, but unsolicited reviews, if of good quality, may be considered. Reviews are systematic critical assessments of

literature and data sources pertaining to clinical topics, emphasising factors such as cause, diagnosis, prognosis, therapy, or prevention. Reviews should be made relevant to our local setting and preferably supported by local data. The text should not exceed 3000 words and references not more than 40.

Special Reports

This section usually consist of invited reports that have significant impact on healthcare practice and usually cover disease outbreaks, management guidelines or policy statement paper.

Audits

Audits of relevant topics generally follow the same format as original article and the text should not exceed 1,500 words and references not more than 20.

Case reports

Case reports should highlight interesting rare cases or provide good learning points. The text should not exceed 1000 words; the number of tables, figures, or both should not be more than two, and references should not be more than 15.

Education section

This section includes papers (i.e. how to interpret ECG or chest radiography) with particular aim of broadening knowledge or serve as revision materials. Papers will usually be invited but well written paper on relevant topics may be accepted. The text should not exceed 1500 words and should include not more than 15 figures illustration and references should not be more than 15.

Images of interest

These are papers presenting unique clinical encounters that are illustrated by photographs, radiographs, or other figures. Image of interest should include a brief description of the case and discussion with educational aspects. Alternatively, a mini quiz can be presented and answers will be posted in a different section of the publication. A maximum of

three relevant references should be included. Only images of high quality (at least 300dpi) will be acceptable.

Technical innovations

This section include papers looking at novel or new techniques that have been developed or introduced to the local setting. The text should not exceed 1000 words and should include not more than 10 figures illustration and references should not be more than 10.

Letters to the Editor

Letters discussing a recent article published in the BIMJ are welcome and should be sent to the Editorial Office by e-mail. The text should not exceed 250 words; have no more than one figure or table, and five references.

Criteria for manuscripts

Manuscripts submitted to the BIMJ should meet the following criteria: the content is original; the writing is clear; the study methods are appropriate; the data are valid; the conclusions are reasonable and supported by the data; the information is important; and the topic has general medical interest. Manuscripts will be accepted only if both their contents and style meet the standards required by the BIMJ.

Authorship information

Designate one corresponding author and provide a complete address, telephone and fax numbers, and e-mail address. The number of authors of each paper should not be more than twelve; a greater number requires justification. Authors may add a publishable footnote explaining order of authorship.

Group authorship

If authorship is attributed to a group (either solely or in addition to one or more individual authors), all members of the group must meet the full criteria and requirements for authorship described in the following paragraphs. One or more authors may take responsibility 'for' a group, in which case the other group members are not authors, but may be listed in an acknowledgement.

Authorship requirement

When the BIMJ accepts a paper for publication, authors will be asked to sign statements on (1) financial disclosure, (2) conflict of interest and (3) copyright transfer. The correspondence author may sign on behalf of co-authors.

Authorship criteria and responsibility

All authors must meet the following criteria: to have participated sufficiently in the work to take public responsibility for the content; to have made substantial contributions to the conception and de-

sign, and the analysis and interpretation of the data (where applicable); to have made substantial contributions to the writing or revision of the manuscript; and to have reviewed the final version of the submitted manuscript and approved it for publication. Authors will be asked to certify that their contribution represents valid work and that neither the manuscript nor one with substantially similar content under their authorship has been published or is being considered for publication elsewhere, except as described in an attachment. If requested, authors shall provide the data on which the manuscript is based for examination by the editors or their assignees.

Financial disclosure or conflict of interest

Any affiliation with or involvement in any organisation or entity with a direct financial interest in the subject matter or materials discussed in the manuscript should be disclosed in an attachment. Any financial or material support should be identified in the manuscript.

Copyright transfer

In consideration of the action of the BIMJ in reviewing and editing a submission, the author/s will transfer, assign, or otherwise convey all copyright ownership to the Clinical Research Unit, RIPAS Hospital, Ministry of Health in the event that such work is published by the BIMJ.

Acknowledgements

Only persons who have made substantial contributions but who do not fulfill the authorship criteria should be acknowledged.

Accepted manuscripts

Authors will be informed of acceptances and accepted manuscripts will be sent for copyediting. During copyediting, there may be some changes made to accommodate the style of journal format. Attempts will be made to ensure that the overall meaning of the texts are not altered. Authors will be informed by email of the estimated time of publication. Authors may be requested to provide raw data, especially those presented in graph such as bar charts or figures so that presentations can be constructed following the format and style of the journal. Proofs will be sent to authors to check for any mistakes made during copyediting. Authors are usually given 72 hours to return the proof. No response will be taken as no further corrections required. Corrections should be kept to a minimum. Otherwise, it may cause delay in publication.

Offprint

Contributors will not be given any offprint of their published articles. Contributors can obtain an electronic reprint from the journal website.

DISCLAIMER

All articles published, including editorials and letters, represent the opinion of the contributors and do not reflect the official view or policy of the Clinical Research Unit, the Ministry of Health or the institutions with which the contributors are affiliated to unless this is clearly stated. The appearance of advertisement does not necessarily constitute endorsement by the Clinical Research Unit or Ministry of Health, Brunei Darussalam. Furthermore, the publisher cannot accept responsibility for the correctness or accuracy of the advertisers' text and/or claim or any opinion expressed.

UNILATERAL VOCAL CORD PARALYSIS SECONDARY TO RECURRENT LARYNGEAL NERVE STRETCHING FROM MEDIASTINAL SHIFT AFTER PNEUMONECTOMY.

Ameen SAIFUL AZHAR¹, Marina MAT BAKI¹, Thean Yean KEW².

¹Department of Otorhinolaryngology and Department of Radiology², University Kebangsaan Malaysia Medical Centre, Kuala Lumpur, Malaysia.

ABSTRACT

Unilateral vocal cord paralysis (UVCP) is not uncommon and can be due to various causes such as iatrogenic injuries, neoplasm or idiopathic. Damage to vagus nerve and its recurrent laryngeal nerve branch may paralyse the laryngeal muscles causing dysphonia, breathiness, vocal fatigue and aspiration. We reported a rare case of left UVCP where the paralysis was caused by the stretching of left recurrent laryngeal nerve after the patient had undergone right pneumonectomy several years earlier due to lung fungal infection. Patient underwent injection laryngoplasty at our centre and her dysphonia improved temporarily.

Keywords: Laryngoplasty, medialisation, Pneumonectomy, Recurrent laryngeal nerve injuries, Vocal cord paralysis, unilateral.

INTRODUCTION

The three functions of human larynx are airway provision, airway protection and phonation. Unilateral vocal cord paralysis (UVCP) is a disorder that may disrupt these vital functions. UVCP patients present with dysphonia, breathiness, inability to project their voice and vocal fatigue. However typically it does not lead to airway compromise and significant aspiration is invariably present and often relates to coexisting morbidities.^{1,2}

Various studies have been done in the past to evaluate the aetiology of UVCP. Can-

tarella et al. reported that the common cause of UVCP was post thyroidectomy surgery followed by idiopathic and thoracic surgery.³ Other author suggests that idiopathic is the most common aetiology.⁴

Management of UVCP should be tailored individually, taking into account the cause and duration of paralysis; functional, physical and emotional disability; and the patient's voice demand. The treatment of UVCP continues to evolve, although the primary goal is to optimize the glottal closure during phonation and decrease aspiration if present, have remained the same for many years.¹ We report a rare case of a left UVCP secondary to the stretching of left recurrent laryngeal nerve (RLN), in a woman 18 years after undergoing a right pneumonectomy for aspergilloma. To our knowledge, this is the third case reported

Corresponding author: Professor Dr Marina Mat Baki, Otorhinolaryngology Department, Universiti Kebangsaan Malaysia Medical Centre, Jalan Yaakob Latif, Cheras, 56000 Kuala Lumpur, Malaysia.
Tel: +60196534308, Fax: +60391456675
Email: marinamatbaki@ppukm.ukm.edu.my

after Soll in 2009 and Gullung in 2012.^{5,6}

CASE REPORT

A 44-year-old lady, who worked as a teacher, was referred to our clinic with complaints of hoarseness, voice fatigue and occasional aspiration symptoms on drinking for 3 weeks prior to the clinic visit. She has no dysphagia, chronic throat discomfort or reflux symptoms. In the past, she had pulmonary tuberculosis when she was 16 years of age that was fully treated with anti-tuberculosis drug therapy. She subsequently developed complications from aspergilloma in her right lung and underwent a right pneumonectomy in 2000.

Her voice parameters were: 1) voice handicap index-10 (VHI-10), 36/40; 2) Overall dysphonia on GRBAS scale, 3, with main component of breathiness; and maximum phonation time (MPT), 3.6 seconds. On examination, her trachea was deviated to the right. Flexible endoscopy showed left vocal fold palsy in paramedian position with significant phonatory gap. There was no pooling of saliva or suspicious mass seen. Chest x-ray (Figure 1) and CT scan of her neck and thorax (Figure 2) showed absence of the right lung with mediastinal shift and hyperexpansion of the left lung into the right thoracic cavity.

She underwent laryngeal electromyography (LEMG) test that showed reduced recruitment without any spontaneous activities of the left thyroarytenoid muscle. The LEMG results indicated a possibility of neuropraxia with absence of ongoing denervation. The severe mediastinal shift may have resulted in traction injury to the left RLN, resulting in the left UVCP. Injection laryngoplasty (IL) trans-thyrohyoid under local anaesthesia using hyaluronic acid (Juvederm XC Allergan USA) was carried out to medialise the paralysed vocal fold.

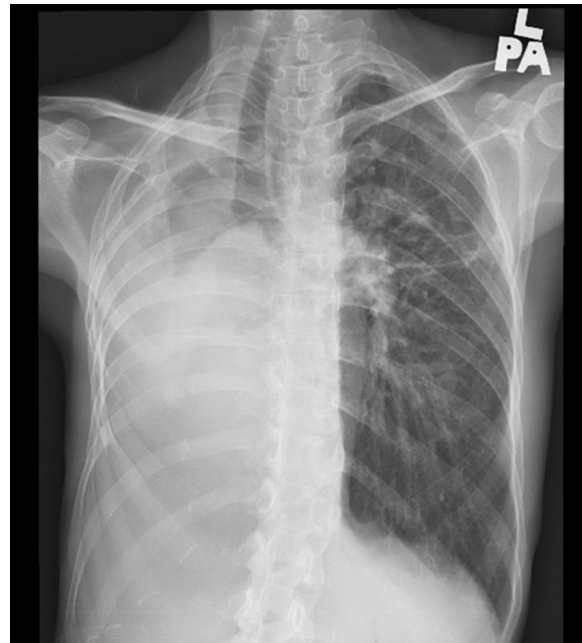

Figure 1: Post-pneumonectomy PA chest radiograph of the patient showing the marked mediastinal shift (including the tracheal) to the right thoracic cavity, with compensatory hyperinflation of the left lung.

Her voice quality improved and at one month post-IL the voice parameters were: 1) voice handicap index-10 (VHI-10), 18/40; 2) Overall dysphonia on GRBAS scale 2; and maximum phonation time (MPT), 5.7 seconds. Her voice quality slowly deteriorates again after 3 months following the IL and she was offered the 'Isshiki type 1 thyroplasty' procedure as a permanent solution to medialise the vocal fold for which she agreed. However on subsequent follow up, she decided against any surgical interventions due to the worsening of her respiratory condition, which require long-term oxygen therapy.

DISCUSSION

Although rare, vocal cord paralysis is a well-documented complication of thoracic surgeries.^{7,8,9} During the process of embryogenesis, the motor innervation of the larynx from the vagal trunk accompanies the descent of the fourth branchial arch great vessels from the neck into the chest. As a result, the right RLN arches around the right subclavian artery,

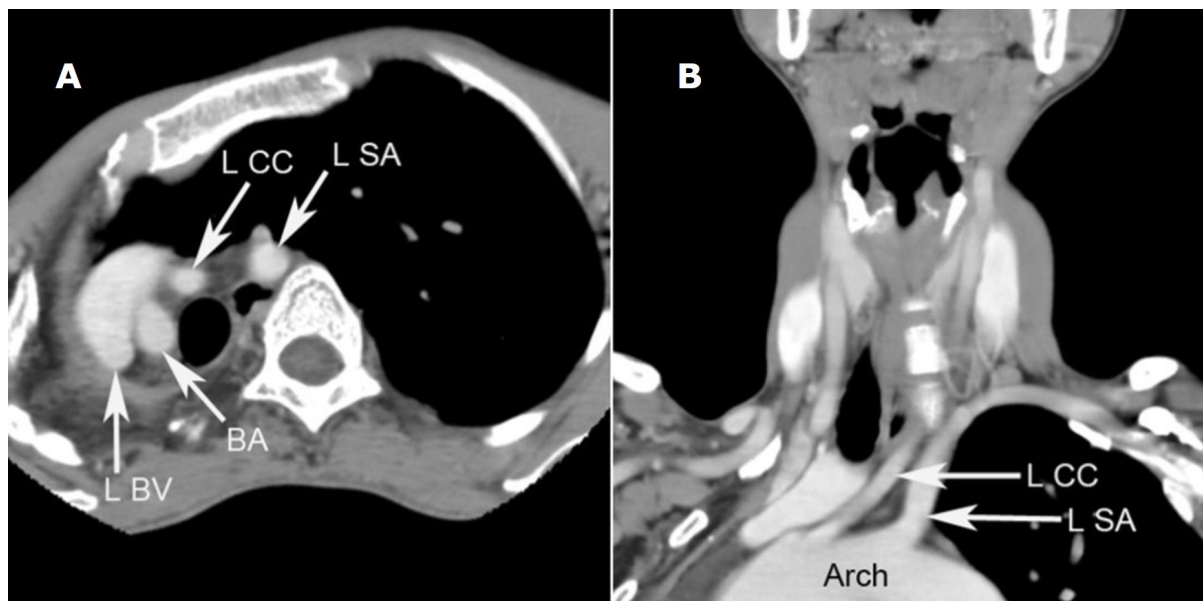

Figure 2A and 2B: CT angiography of the great vessels in axial plane (A) and reconstructed in coronal plane (B). (LSA=left subclavian artery, LCC=left common carotid artery, BA=brachiocephalic artery, L BV=left brachiocephalic vein.) Severe displacement of the great vessels is depicted, with the aortic arch and ostia of all the great vessels located right of midline. Note also the counterclockwise rotation of the great vessels and aorta (usually showing an oblique posteroanterior course; it now displays a horizontal course as seen in B). An increased distance is noted between the left subclavian and common carotid arteries, most plausibly explained by the rotation. The left vagus nerve descends the neck within the carotid sheath and crosses the left subclavian artery, entering the thorax between the left common carotid and subclavian arteries. The left RLN loops around the aortic arch (distal to the ligamentum arteriosus) and enters the aortopulmonary window (asterisk in B), indicating that left RLN nerve is now located to the right of midline which been susceptible to stretch injury.

while the left RLN travels further caudally around the arch of the aorta. Because of their location, these structures are susceptible to direct involvement by mediastinal and apical intrathoracic malignancies, and are also prone to injury during upper thoracic surgical procedures. The left side is usually more affected than the right side in view of its long intrathoracic segment. According to a study by Nishimaki et al., the commonest (45%) post-operative complication of extended radical oesophagectomy for thoracic oesophageal cancer is vocal cord paralysis.¹⁰ A study by Filairi showed that 31% of patients who underwent left lung resection and mediastinal lymph node dissection for cancer suffer vocal fold dysfunction.¹¹ Alloubi reported 18.5% of patients suffered left RLN injuries following pneumonectomy.¹²

There are several mechanisms of injury to the RLN during cardiothoracic or mediastinal surgery. It can be due to median sternotomy and/or sternal traction pulling laterally on both subclavian arteries. Sternotomy

may cause direct trauma to the RLN or indirect injury secondary to excessive sternal traction resulting in either neuropraxia or neurotmesis.¹³ Traction on the esophagus due to an unnatural position of the head and neck during surgery may also cause injury to the RLN.¹⁴ The RLN may also be injured during direct manipulation and retraction of the heart during open-heart procedures. With equal traction on the RLN, transmitted from the heart to the major vessels, the shorter right nerve has more force applied to its fibers with more likelihood of being injured.¹⁵ Most of the injuries reported after open-heart surgeries, appear to be secondary to neuropraxia with no major irreversible damage to the RLN.

In contrast to the direct iatrogenic cause of UVCP in cardiothoracic or mediastinal surgery, UVCP long after pneumonectomy took a different mechanism of nerve injury, as the RLN was not injured during the surgery. After pneumonectomy, the RLN of contralateral side is susceptible to stretch injury as the mediastinum and the remaining lung shift

to the side of pneumonectomy. The stretching, over a period of time, will cause demyelination of the nerve.

In this case, the patient underwent right pneumonectomy in view of pulmonary aspergillosis. She was well until after about 15 years after the procedure that she complained of hoarseness, voice fatigue and aspiration symptoms. In the absence of recent surgery, the most plausible explanation for her left vocal cord paralysis is the stretch injury induced by mediastinal shift following the previous right pneumonectomy. This was confirmed on LEMG testing which reported neuropraxia. She underwent trans-thyroid injection laryngoplasty using hyaluronic acid (Juvederm XC) under local anaesthesia and her voice improved temporarily for 3 months.

Incidence of UVCP long after pneumonectomy is extremely rare. To our knowledge, UVCP following pneumonectomy had been reported twice in the literature. In our case, the voice was assessed, pre- and post-IL, with the VHI-10 score, GRBAS scale and MPT. Laryngeal EMG was also performed to assess the neuromuscular status of the larynx. We found that these important assessments were lacking in the previous similar case reports.

Soll reported the first case in 2009 where a patient presented with hoarseness due to left RLN palsy one year after right pneumonectomy, possibly due to the shift of the mediastinum to the right causing a prolonged traction of the nerve.⁵ After pneumonectomy the mediastinum shifts to the site of the removed lung and the lung in the contralateral hemithorax becomes hyperinflated. This results in a counter clockwise rotation to the right of the heart and the tracheobronchial tree after right pneumonectomy. The left main stem bronchus becomes stretched and the lower lobe bronchus is kinked over the descending aorta, which functions as a fulcrum.

Gullung reported the second case of UVCP after pneumonectomy in 2012.⁶ After left pneumonectomy, the mediastinum shifts toward the side of surgery, moving posterior with rotation of the heart and great vessels in a clockwise direction as it shifts to the left. The remaining lung undergoes hyperinflation towards the side of pneumonectomy. As the right RLN branches from the vagus nerve passes under the innominate artery near the bifurcation, it is susceptible to stretch injury as these vessels shift. The cumulative effect over months could have caused delayed conduction, demyelination, or axonal degeneration of the nerve.

CONCLUSION

In conclusion, UVCP caused by stretching of the RLN is a rare occurrence and this is the third of such cases reported. Patients undergoing pneumonectomy for any reasons may need to be informed regarding this complication as it may occur months to years after the surgery. Various methods, surgical and non-surgical, are available to improve the patient's voice as well as quality of life. Eventually, patients' preference and expectations, cause and onset of paralysis, pre-operative laryngoscopic findings, duration of therapeutic effect, surgeon preference and cost are all crucial factors in defining the most ideal intervention for patient with UVCP.

REFERENCES

- 1: Hoff PT, Hogikyan ND. Unilateral vocal fold paralysis. *Current Opinion in Otolaryngology & Head and Neck Surgery.* 1996;4:176-181.
- 2: Nelson JL, Woodson GE. Airway obstruction due to unilateral vocal fold paralysis. *Laryngoscope.* 2013;123(4):969-74.
- 3: Cantarella G, Dejonckere P, Galli A. A retrospective evaluation of the etiology of unilateral vocal cord paralysis over the last 25 years. *Eur Arch Otorhinolaryngol.* 2017;274(1):347-353.
- 4: Yumoto E, Minoda R, Hyodo M, Yamagata T. Causes of recurrent laryngeal nerve paralysis.

- Auris Nasus Larynx. 2002;29(1):41-5.
- 5: Christopher Soll, Dieter Hahnloser, Thomas Frauenfelder. The postpneumonectomy syndrome: clinical presentation and treatment. *European Journal of Cardio-thoracic Surgery.* 2009;35:319-324.
 - 6: Gullung JL, Halstead LA. Recurrent Laryngeal Nerve Paresis Postpneumonectomy Contralateral to Site of Surgery. *Ann Thorac Surg.* 2012;94:628-30.
 - 7: Horn KL, Abouav J. Right vocal cord paralysis after open heart operation. *Ann Thorac Surg.* 1979;27(4):344-346.
 - 8: Lederman RJ, Breuer AC, Hanson MR. Peripheral nervous system complications of coronary artery bypass graft surgery. *Ann Neurol.* 1982;12(3):297-301.
 - 9: Shafei H, El Kholy A, Azmy S. Vocal cord dysfunction after cardiac surgery. An overlooked complication. *Eur J Cardiothorac Surg.* 1997;11(3):564-566.
 - 10: Nishimaki T, Suzuki T, Suzuki S, Kuwabara S, Hatakeyama K. Outcomes of extended radical esophagectomy for thoracic esophageal cancer. *J Am Coll Surg.* 1998;186(3):306-312.
 - 11: Filaire M, Mom T, Laurent S, Harouna Y, Naamee A, Vallet L, Normand B, Escande G. Vocal cord dysfunction after left lung resection for cancer. *Eur J Cardiothorac Surg.* 2001; 20(4):705-11
 - 12: Alloubi I, Jougon J, Delcambre F, Baste JM, Velly JF. Early complications after pneumonectomy: retrospective study of 168 patients. *Interact Cardiovasc Thorac Surg.* 2010;11(2):162-5.
 - 13: Hamdan AL, Moukarbel RV, Farhat F, Obeid M. Vocal cord paralysis after open-heart surgery. *Eur J Cardiothorac Surg.* 2002;21(4):671-4.
 - 14: Tiche LL. Causes of recurrent laryngeal nerve paralysis. *Arch Otolaryngol.* 1976;102:259-261.
 - 15: Hodgman JR, Cosgrove DM. Post hospital course and complications following coronary artery bypass. *Cleve Clin Q.* 1976;43:125.
-