

Ian C BICKLE



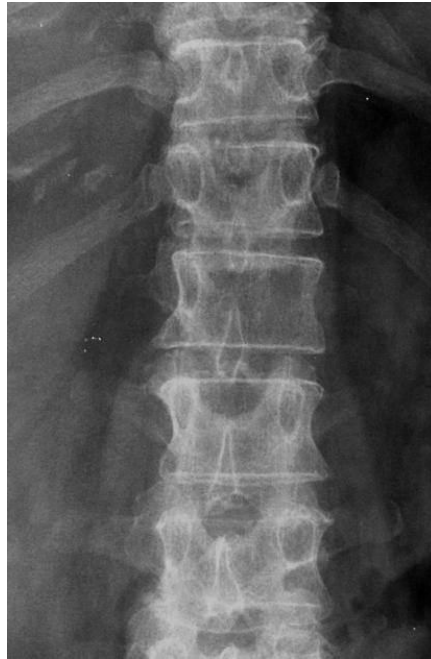

A middle-aged lady presented with history of back pain that was progressively getting worst. Spine examination revealed mild upper lumbar tenderness but no obvious deformities. A spine radiographs was performed (**Panel**).

Q: What does the anteroposterior radiograph show and what is the diagnosis?

Answer: refer to page 146

Correspondence author: Ian C BICKLE
Department of Radiology, RIPAS Hospital,
Bandar Seri Begawan BA 1710, Brunei Darussalam
Tel: +673 2242424 Ext 6306
Fax: +673 2 242690
E mail: firbeckkona@gmail.com