

Azim DAUD, Ian BICKLE, Vui Heng CHONG



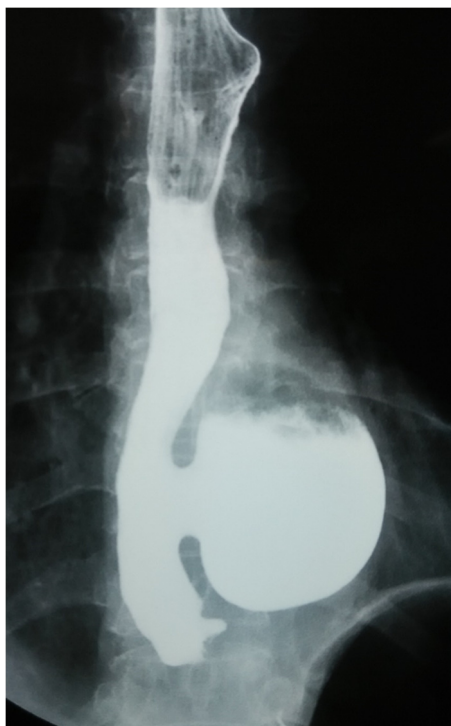

The elderly lady presented with chronic history of intermittent dysphagia. This episodes tend to be brought on when she eats too fast and was better with semisolid food. She had some mild weight loss. A barium swallow was done (**Panel**).

What is the diagnosis?

Answer: refer to page 88

Correspondence author: Vui Heng CHONG
Division of Gastroenterology and Hepatology,
Department of Medicine, RIPAS Hospital, Bandar Seri
Begawan, BA 1710, Brunei Darussalam.
Tel: +673 2242424
E mail: chongvuih@yahoo.co.uk