

**Irfan MOHAMAD, Hazama MOHAMAD, Salmah WIN MAR**



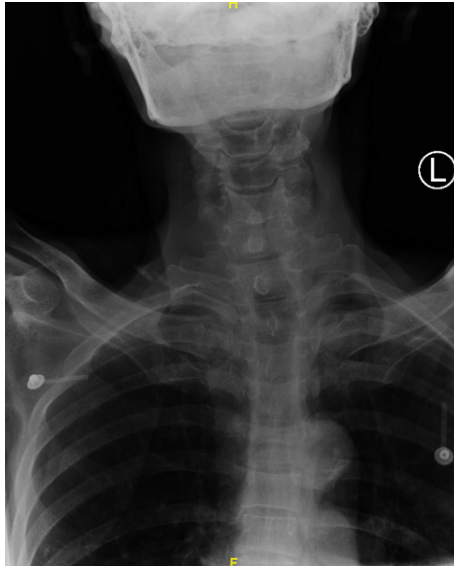

An 87-year-old man presented with noisy breathing of one day duration. Symptom of hoarseness appeared several months before this acute respiratory distress episode. A neck radiograph on anteroposterior view was obtained (**Panel**).

**What sign does the radiograph show and what is the diagnosis?**

**Answer:** refer to page 126

**Correspondence author:** Irfan Mohamad  
Department of Otorhinolaryngology-Head & Neck  
Surgery, School of Medical Sciences, Universiti Sains  
Malaysia Health Campus, 16150 Kota Bharu, Kelantan,  
Malaysia  
E mail: irfankb@usm.my