

Shiraz AHMAD, Pramod DEVKOTA, Ketan C PANDE.



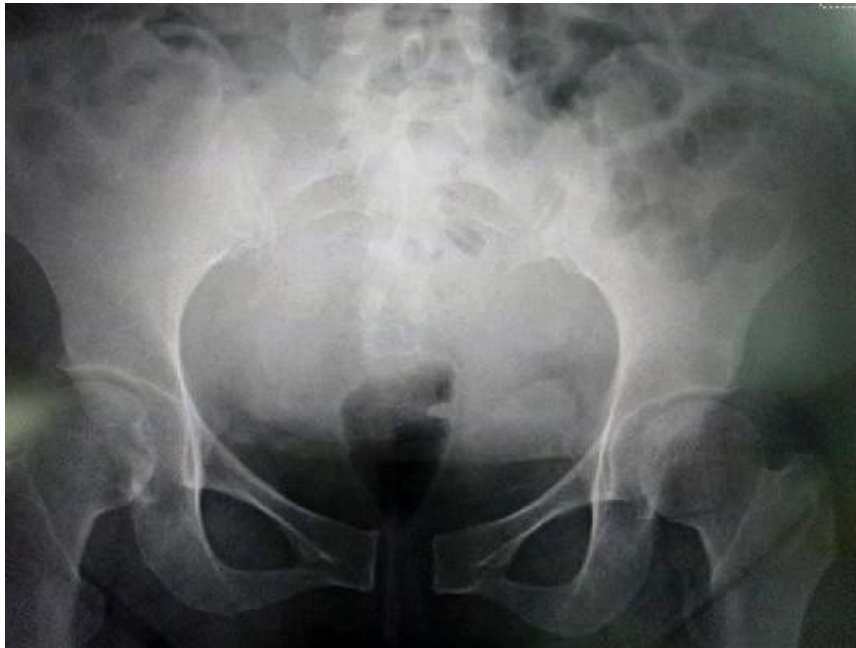

Figure 1

A 28 years old primigravida presented with acute lower abdominal pain and difficulty walking following a vacuum assisted vaginal delivery. On examination there was tenderness over the pubic area, but did not have any clinical signs in her lower limbs.

A radiograph was taken. (Figure 1)

What is the diagnosis?

Answer: refer to page 77

Correspondence author: Dr Pramod Devkota, MBBS MS (Ortho), Department of Orthopaedics and Trauma Surgery, Suri Seri Begawan Hospital, Kuala Belait, Brunei Darussalam.
E-mail- pramodcd@yahoo.com
Tel: +673-3335331 ext 4076
