

Prempreet Kaur Manjit SINGH, TEOH Jian Woei, Zakinah YAHAYA, FONG Voon Hoong, Mohd Razif MOHAMAD YUNUS



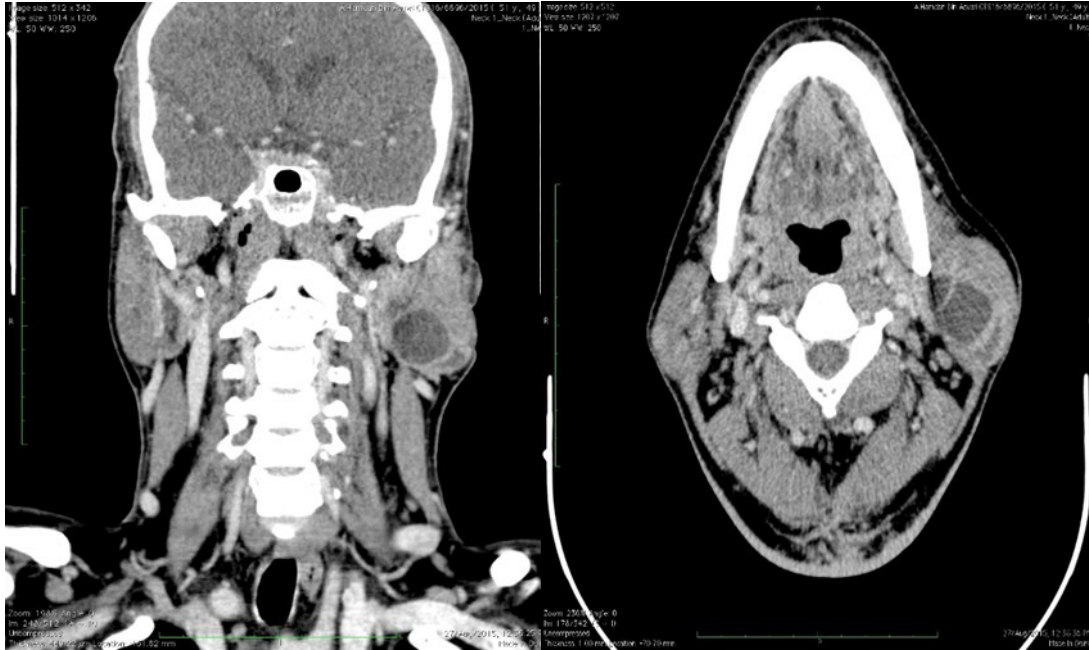

Figure 1a

Figure 1b

A 49 years old Malay gentleman presented with left painless parotid mass of three years duration with no other significant symptoms. Patient gave a history of visiting a brothel 10 years ago. Clinical examination noted a firm and fixed left parotid mass measuring 4x4cm. CT scan of the neck confirmed a single left parotid cyst with thick enhancing wall (Figure 1a&b). FNAC of the mass showed mainly inflammatory cystic content with no malignant cells.

What is the diagnosis?

Answer: refer to page 144

Correspondence author: Dr. Prempreet Kaur Manjit SINGH
Department of Otorhinolaryngology, General Hospital Kuala Lumpur, Kuala Lumpur, Malaysia
email: prempreet_kaur84@yahoo.com