

Abdul Wahab MOHD, Irfan MOHAMAD, Wan Syamimee WAN GHAZALI, Khairul Bariah JOHAN



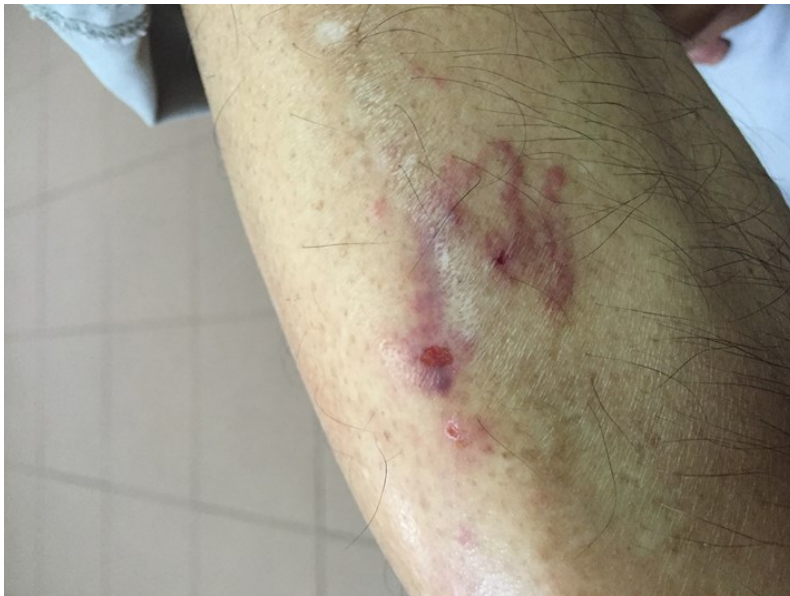

Figure 1

A 66-year-old gentleman, with no past medical illness complained of itchiness over the shin. It was associated with skin rash for past 2 weeks. Initially it was a small-sized, macular lesion however extending and migrating in thread-like pattern. His hobby is gardening.

What is the diagnosis?

Answer: refer to page 179

Correspondence author: Dr Irfan Mohamad, Associate Professor, Department of ORL-HNS, School of Medical Sciences, Universiti Sains Malaysia Health Campus, 16150 Kota Bharu, Kelantan, Malaysia.
Tel: 09-7676420 Fax: 09-7676424
Email: irfankb@usm.my