

Chee Fui CHONG



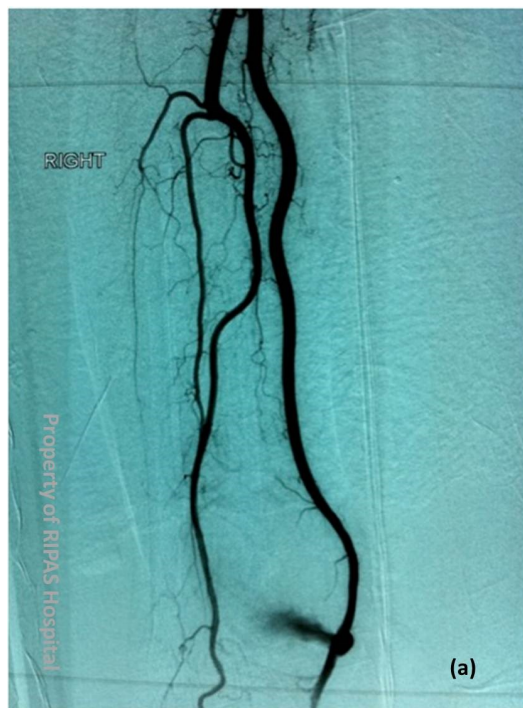

Figure 1

A 25-year-old man presented to Accident and Emergency Department with a bruise and swelling in his right lower thigh, having been bitten by a dog yesterday evening. On clinical examination, the lower third of his right thigh was swollen, tense and tender as well as pulsatile. There was also two deep punctured wound which have clotted off. A right femoral angiogram was requested and is shown in Figure 1.

What is the diagnosis?

Answer: refer to page 219

Correspondence author: Mr Chee Fui CHONG,
Department of Radiology, RIPAS Hospital, Bandar Seri
Begawan BA1710, Brunei Darussalam.
Email: william.chong@moh.gov.bn